

# Journal of Clinical Otorhinolaryngology

Serkan Dedeoğlu

Open Access Research Article

# **Evaluation of Patients with Malignant otitis external Treated in Our Clinic**

### Serkan Dedeoğlu 1\*, Muhammed Ayral 2, Serdar Ferit Toprak 2

- <sup>1</sup> University of Health Sciences Gazi Yasargil Training and Research Hospital, Department of Otorhinolaryngology, Diyarbakır,21100 Turkey.
- <sup>2</sup> Dicle University, Department of Otorhinolaryngology, Diyarbakır,21100 Turkey.
- \*Corresponding Author: Serkan Dedeoğlu, University of Health Sciences Gazi Yasargil Training and Research Hospital, Department of Otorhinolaryngology, Diyarbakır,21100 Turkey.

Received date: January 02, 2022: Accepted date: January 11, 2022: Published date: January 29, 2022

**Citation:** Serkan Dedeoğlu, Muhammed Ayral, Serdar Ferit Toprak, (2023). Evaluation of Patients with Malignant otitis external Treated in Our Clinic. *Journal of Clinical Otorhinolaryngology* 5(2); DOI: 10.31579/2692-9562/056

**Copyright:** © 2023 Serkan Dedeoğlu, This is an open access article distributed under the Creative Commons Attribution License, which permits unrestricted use, distribution, and reproduction in any medium, provided the original work is properly cited

#### **Abstract**

#### **Background**

Malignant otitis is a disease that occurs after an external ear canal infection and spreads towards the skull base. It is a complex condition to treat because it shows clinical differences between patients and different responses to treatment. Malignant otitis We investigated the epidemiology and treatment management of patients hospitalized with external diagnoses.

#### **Material and Methods**

This study was carried out between January 2014 and May 2020 in Dicle University ENT Clinic, which was treated and treated with malignancy. Otitis was designed as a retrospective study that analyzed 22 patients diagnosed with externa.

#### **Results**

All patients in the study had diabetes. He had diabetes mellitus. Pseudomonas aeruginosa was grown in the culture of 17 of the patients. Although otalgia was the most common symptom, discharge from the external ear canal and development of edema and obstruction were also observed. Two of our patients were hospitalized again as a result of recurrence.

#### Conclusion

Malignant disease in the practice of otolaryngology otitis It is a complex disease to treat due to the lack of a standard treatment protocol for externa. Therefore, early diagnosis and early initiation of treatment reduce the patients' hospital stay. Early diagnosis and treatment are the most critical factors in reducing mortality and morbidity.

**Keywords:** malignant otitis externa; otalgia; pseudomonas aeruginosa; external otitis; necrotizing otitis externa

#### Introduction

Necrotizing otitis externa, also known as malignant otitis externa (MOE), is an aggressive disease of the external auditory canal that can spread to the mastoid region and skull base [1]. The first reported patient was fatal temporal bone osteomyelitis due to infection originating from the [2]. For the first time, Chandler et al . by 'Malignant otitis externa 'named it[3]. Severe otalgia and purulent discharge from the ear are common symptoms. Otoscopic examination, otitis While an appearance similar to an externa is formed, edema formation in the bone-cartilage region and granulation appearance are malignant. otitis in favor of the [4]. With temporal bone involvement, cranial nerve paralysis (most commonly facial nerve, then

other cranial nerves IX, X, XII) may cause meningoencephalitis and brain abscess [5]. The most common pathogen is pseudomonas aeruginosa, but staphylococcus aureus, aspergillus, and candida are [6]. The incidence of MOE in the community is very low. Diabetes with MOE in older people and a low immune system is more common in Mellitus (DM) patients. Approximately 90% of MOE patients appear to have DM disease. The primary protocol in the treatment is antipseudomonal drugs. It was previously reported that mortality was close to 50%, and recurrence rates were very high in systemic medications. With the discovery of fluoroquinolones, the cure rate has increased to 90%. Generally, treatment can take 6-8 weeks [7]. In cases where some patients do not respond to this treatment, MOE due to [8]. Our study aimed to evaluate the clinical

symptoms and response to therapy of MOE patients who applied to our clinic.

antibiotics and antibiotic ear drops were given to these patients. One week

#### **Materials and Methods**

This study was carried out retrospectively according to the ethical standards stated in the 1964 Declaration of Helsinki, and publication ethics were followed. The Dicle University Faculty approved our study of the Medicine Ethics Committee. Ethics committee decision no. 311 dated 06.05.2021 was approved. This study was carried out between January 2014 and May 2020 in Dicle University ENT Clinic, which was treated and treated with malignancy. Otitis retrospective analysis of 22 patients diagnosed with externa was done by scanning the patient files and obtaining permission from the hospital management. The diagnosis of MOE was made by supporting the findings originating from the external ear canal towards the skull base with computed tomography (CT). The patients' demographics, comorbidities, clinical symptoms, length of hospital stay, culture results, imaging methods, treatment, and surgical intervention were evaluated. Ceftriaxone 1g was started in our hospitalized patients, and other antibiotics were added according to the ear culture results. The patients were discharged after the decrease in otalgia and the cessation of ear discharge. Oral later, he was called for control. It was treated until the symptoms disappeared. These results were compared in the literature.

#### Results

Of the 22 patients in the study, 14 were male, and eight were female. The mean age was 58 (34-82). All patients had DM. The number of patients whose right ear was affected was 13. The patient whose left ear was affected was 9. It was observed that two of our patients were treated for the hematological disease. Despite the topical treatment for otalgia and otorrhea, CT scans were performed because no improvement was observed in all patients. The diagnosis of MOE was left by combining clinical findings and examinations. Ear cultures were taken from all patients. Pseudomonas in 16 aeruginosa, staphylococcus in 2 aurei, and four did not reproduce. All patients had otalgia and ear discharge. Hearing loss was seen in 19 (86%) patients. Edema (91%) and granulation tissue (27%) occurred in the external ear canal. Facial paralysis was observed in one patient, and it was observed that he completely recovered after the treatment. In the anamnesis of two of our patients, we determined that they were treated for hematological diseases. Two of our patients are non-Hodgkin and received treatment for lymphoma. In Table I, we presented the clinical findings of the patients.

# Clinical findings Number (%)

Average age 58

Female to male ratio 8/14

Otalgia 22 (100)

ear discharge 22 (100)

Right ear infection 13 (59)

Left ear infection 9 (41)

Hearing loss 19 (86)

Fever 16 (73)

Edema in the external ear canal 20 (91)

Granulation in the external auditory canal 6 (27)

chronic otitis media presence 4 (18)

Facial nerve palsy 1 (4.5)

diabetes Presence of mellitus 22 (100)

Presence of hypertension 15 (68)

Previous hematological disease 2 (9)

# **Table I.** Clinical findings of MOE patients

Sedimentation rate (81%) and elevated C-reactive protein (68%) were present in many of our patients. The number of patients with Hba1c levels higher than ten was heightened. The mean length of hospital stay was 14  $\pm 2.3$ . Systemic and topical antibiotic therapy was used in all patients. The mean duration of treatment was 12  $\pm 3.6$  weeks. In two of our patients,

recurrence was observed one week after discharge, and after two weeks of treatment, complete recovery was achieved. Bone destruction was observed on CT of five patients. Laboratory, radiological, microbiological, and treatment conditions of MOE patients are shown in Table II

#### Results Number (%)

Sedimentation rate(>40mm/hr) 18 (81)

C-reactive protein (>10mg/L) 15 (68)

Hbalc (%)

< 7 (control good) 4 (18)

7-10 (poor control) 6 (27)

> 10 (poor control) 12 (55)

P. aeruginosa 16 (73)

S. auerus 2 (9)

No growth on swab 4 (18)

Average length of hospital stay 14 ±2.3

Bone destruction on CT 5 (22)

topical antibiotics 22(100)

Systemic antibiotic use 22(100)

Average treatment week 12 ±3.6

Relapse after discharge 2 (9)

#### **Discussion**

MOE is a complicated disease to treat. Its treatment may be long-term, and it is necessary to follow this treatment closely. Undiagnosed or under-treated MOE may spread to the skull base, resulting in meningitis, lateral sinus thrombosis, or jugular vein may cause significant complications such as [9]. The most common clinical manifestation of many cases is ear pain. This pain may also be associated with temporal and occipital headaches. Edema, granulation formation, and discharge in the external ear canal are seen in all MOE cases [10]. Ear pain was observed in all of our patients in our study. Many of our patients present edema, granulation tissue, and discharge in the external ear canal. There is no difference between the right ear and the left ear in terms of MOE formation. There is no relationship between [11]. Our study observed that facial paralysis developed in one of our patients and wholly recovered after treatment.

In many studies in the literature, it is more common for patients with MOE to be elderly, have DM, chronic renal failure, and immunodeficiency diseases [12]. Twelve of our patients had high Hba1c levels and had uncontrolled DM, which is consistent with our literature search. MOE development in diabetic patients is related to [7]. Fifteen of our patients had hypertension (HT) with DM, and two patients had non-Hodgkin's disease. We saw that he had been treated for lymphoma.

We found that in 18 of our patients, the ESR rate was 40 mm/hr higher. We determined that clinical symptoms decreased as the ESR rate returned to normal. Thus, we thought that the ESR rate could be a parameter we could use to respond to treatment. Studies in the literature showed a relationship between ESR rate and regression in clinical symptoms [13]. Likewise, we found that the CRP value was above 10 mg/L in 15 patients. We thought that the decrease in CRP could be used to evaluate the response to MOE treatment. As the symptoms in our patients decreased, CRP decreased to normal levels. When CRP is considered together with clinical and radiological findings, it may show a response to treatment [14].

P.aeruginosa was the most common pathogen in our study with 16 patients. In many publications, it is stated that [15]. Staphylococcus in two patients' aureus and the other four patients showed no growth in the culture. CT scan was performed on all our patients. Bone destruction was observed on CT of five patients. One of our patients had facial nerve palsy and wholly recovered after treatment. Studies have shown that facial nerve palsy does not affect the [16]. Systemic antibiotic therapy with ciprofloxacin or ceftazidime and gentamicin, or Pseudomonas aeruginosa effective semisynthetic penicillin and aminoglycoside combination is recommended until the disease is brought under control [11]. Hyperbaric oxygen therapy can be an adjunctive method in patients resistant to antibiotic therapy [17]. Systemic and topical antibiotic therapy was started in all our patients. Regular ear lavage and treatment for diabetes control were provided. Drops with ciprofloxacin were used in topical treatment. Ciprofloxacin was used in systemic therapy. Oral ciprofloxacin was given after discharge. The mean duration of treatment ±was found to be 12 3.6 weeks. We had two patients with recurrence in the first week after release, and they were hospitalized again, and systemic antibiotic therapy was started. No reproduction was observed afterward.

# Conclusion

MOE remains a complex disease to manage due to the lack of a standardized treatment protocol. In our study, Severe otalgia, edema, otorrhea in the external auditory canal, and facial nerve palsy were seen in MOE patients. They were primarily elderly patients, and all patients had diabetes and were immunocompromised. When MOE is diagnosed, systemic antibiotics are

preferred for treatment. CT and magnetic resonance (MR) has an essential role in the diagnosis and follow-up of patients with MOE. has its place. CT scans may not reveal soft tissue changes early in MOE. If clinical suspicion of MOE persists, MRI is required. To correctly manage and eradicate MOE, clinicians should evaluate clinical symptoms and signs and assess radiological imaging results and assays for inflammatory markers.

#### **Ethics approval**

This research complied with all relevant national regulations, institutional policies, and the principles of the Declaration of Helsinki and was approved by the Dicle University Faculty of Medicine Ethics Committee (approval number: 06.05.2021 / 311).

#### References

- Singh, A. and M.A. (2005). Khabori, Skull base osteomyelitis: diagnostic and therapeutic challenges in atypical presentation. Otolaryngology—Head and Neck Surgery, 133(1): 121-125.
- 2. Meltzer, P.E. and G. Kelemen. (1959). Pyocyaneous osteomyelitis of the temporal bone, mandible and zygoma. The Laryngoscope. **69**(10): p. 1300-1316.
- 3. Chandler, J.R. (1968). Malignant external otitis. The Laryngoscope, **78**(8): p. 1257-1294.
- Ali, T., K. Meade, S. Anari, M. ElBadawey, and I. (2010).
  Zammit-Maempel, Malignant otitis externa: case series. The Journal of Laryngology & Otology. 124(8): p. 846-851.
- 5. Grandis, J.R., B.F. Branstetter, and L.Y. Victor. (2004). The changing face of malignant (necrotising) external otitis: clinical, radiological, and anatomic correlations. The Lancet infectious diseases. **4**(1): p. 34-39.
- 6. Pulcini, C., P. Mahdyoun, E. Cua, I. Gahide, L. Castillo, and N. Guevara. (2012). Antibiotic therapy in necrotising external otitis: case series of 32 patients and review of the literature. European journal of clinical microbiology & infectious diseases. **31**(12): p. 3287-3294.
- Carfrae, M.J. and B.W. Kesser. (2008). Malignant otitis externa. Otolaryngologic Clinics of North America. 41(3): p. 537-549.
- Hasibi, M., M.K. Ashtiani, M. Motassadi Zarandi, N. Yazdani, P. Borghei, A. Kuhi, et al. (2017). A treatment protocol for management of bacterial and fungal malignant external otitis: a large cohort in Tehran, Iran. Annals of Otology, Rhinology & Laryngology, 126(7): p. 561-567.
- Nawas, M.T., V.J. Daruwalla, D. Spirer, A.G. Micco, and A.J. Nemeth. (2013). Complicated necrotizing otitis externa. American Journal of Otolaryngology. 34(6): p. 706-709.
- Courson, A.M., H.R. Vikram, and D.M. Barrs. (2014). What are the criteria for terminating treatment for necrotizing (malignant) otitis externa? The Laryngoscope. 124(2): p. 361-362.
- Soudry, E., B.Z. Joshua, J. Sulkes, and B.I. Nageris. (2007). Characteristics and prognosis of malignant external otitis with facial paralysis. Archives of Otolaryngology–Head & Neck Surgery. 133(10): p. 1002-1004.
- Walshe, P., M. Cleary, W.R. McConn, and M. Walsh, Malignant otitis externa--a high index of suspicion is still needed for diagnosis. Irish medical journal. (2002). 95(1): p. 14-16.
- Loh, S. and W.S. Loh. (2013). Malignant otitis externa: an Asian perspective on treatment outcomes and prognostic factors. Otolaryngology—Head and Neck Surgery. 148(6): p. 991-996.
- Sharma, S., T. Corrah, and A. Singh. (2017). Management of necrotizing otitis externa: our experience with forty-three patients. J Int Adv Otol. 13(3): p. 394-398.

J. Clinical Otorhinolaryngology

Copy rights @ Yadranko Ducic, et all.

- Franco-Vidal, V., H. Blanchet, C. Bebear, H. Dutronc, and V. Darrouzet. (2007). Necrotizing external otitis: a report of 46 cases. Otology & Neurotology. 28(6): p. 771-773.
- 16. Mani, N., H. Sudhoff, S. Rajagopal, D. Moffat, and P.R. Axon. (2007). Cranial nerve involvement in malignant external otitis:
- implications for clinical outcome. The Laryngoscope. 117(5): p. 907-910.
- 17. Babiatzki, A. and J. Sade. (1987). Malignant external otitis. The Journal of Laryngology & Otology. **101**(3): p. 205-210.

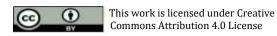

To Submit Your Article Click Here: Submit Manuscript

DOI: 10.31579/2692-9562/056

# Ready to submit your research? Choose Auctores and benefit from:

- > fast, convenient online submission
- rigorous peer review by experienced research in your field
- rapid publication on acceptance
- > authors retain copyrights
- > unique DOI for all articles
- immediate, unrestricted online access

At Auctores, research is always in progress.

Learn more <a href="https://www.auctoresonline.org/journals/journal-of-clinical-otorhinolaryngology">https://www.auctoresonline.org/journals/journal-of-clinical-otorhinolaryngology</a>