

Journal of Neuroscience and Neurological Surgery

Rodriguez-Leyva Ildefonso *

Open Access

Research Article

Migrainous vertigo. An Approach

García Silvia1, Velez-Jimenez Karina2, Rodriguez-Leyva Ildefonso3*

¹Clinical Research Department, Centro Medico Nacional "20 de Noviembre", ISSSTE, Mexico City

²President of AMCEMIG (Asociación Mexicana para el Estudio de la Cefalea y Migraña), Mexico City

³Neurology Department, Medicine Faculty, Universidad Autonoma de San Luis Potosi, México

*Corresponding Author: Rodriguez-Leyva Ildefonso, Neurology Department, Medicine Faculty, Universidad Autonoma de San Luis Potosi, México

Received date: December 23, 2020; Accepted date: December 29, 2020; Published date: January 08, 2021

Citation: García Silvia, Velez-Jimenez Karina, Rodriguez-Leyva Ildefonso. (2021) Migrainous Vertigo. An Approach. J. Neuroscience and Neurological Surgery. 8(1); DOI:10.31579/2578-8868/152

Copyright: © 2021 Erick Ariñez Barahona, This is an open-access article distributed under the terms of The Creative Commons Attribution License, which permits unrestricted use, distribution, and reproduction in any medium, provided the original author and source are credited

Abstract:

Background: Migraine and vertigo are highly prevalent; their simultaneous presentation is frequent and may require a different diagnostic approach than that used for migraine and vertigo separately. Migraine vertigo is recognized as a defined entity within the IHS classification of headaches.

Methods: We reviewed the principal manifestations of peripheral and central affection (brainstem) that explain this clinical picture presentation, reviewed the general characteristics, epidemiology, semiology, treatment and prognosis.

Results: The symptomatology suggest that the pathophysiology occurs as a vascular problem with aseptic inflammation and also affects the posterior territory. Although the condition's evolution is usually favorable, its dramatic presentation requires a detailed diagnostic approach (clinical and image), although the treatment does not differ from migraine's general management.

Conclusion: The vestibular migraine or Migrainous Vertigo is an already defined entity, although the treatment is similar to the migraine with and without aura.

Keywords: migraine; vertigo; migrainous vertigo; comorbility; dizziness.

BACKGROUND

Both migraine and vertigo are common and both individually have a high prevalence in the general population; 16% for migraine and 7% for vertigo. [1] The expected concurrency would be 4 % of the general population by pure chance.(2) The epidemiological evidence suggests that one of each four subjects with benign paroxysmal positional vertigo (BPPV) have migraine. [3] The differential diagnosis includes benign paroxysmal positional vertigo, Meniere's disease, cerebellar disorders, and anxiety syndromes that may present with dizziness. [4]

Migrainous vertigo (MV): vertigo directly caused by the migraine phenomenon, which can be said to affect more than 1% of the general population. [5]

MV presents with attacks of spontaneous or positional vertigo lasting from seconds to days. The pictures associate headache, phonophobia, photophobia, and auras with cochlear symptoms, which can be mild to moderate and even manifest with spontaneous or positional central nystagmus and frequently with unilateral vestibular hypofunction. [6]

In symptom-free intervals, the vestibular test has low diagnostic value since the findings are non-specific. MV treatment is adopted in migraine, which includes avoidance of triggers, stress management, and

pharmacotherapy for acute attacks, and of course, prophylaxis to avoid relapses. [7]

EPIDEMIOLOGY

The MV is the most common cause of vertigo in adults. It has a prevalence of 1 to 2.7%. [8] It predominates in women (2-6 / 1). It mainly affects the population between the third and fourth decade of life. The patient usually has a family history of migraines, and the sufferer usually has motion sickness (the patient quickly becomes motion sick). [9]

DIAGNOSTIC APPROACH

The diagnosis of vestibular migraine is predominantly clinical, based on family history and the recurrent presence of vestibular and migraine symptoms. [10]

The temporal association between vestibular symptoms and migraine manifestations are intermittent and with the adequate exclusion of other causes of vestibular problems. Symptoms required for the diagnosis of vestibular migraine include various types of vertigo and dizziness induced by movements of the head, with associated nausea. [11]

Symptoms are usually moderate or severe in intensity. The duration of the episodes is limited to a period between 5 minutes and 72 hours, according with the IHS Diagnostic Criteria. [12] They are covered in section A1.6.6

Vestibular migraine (The previously used terms were: vertigo associated with migraine/dizziness; vestibulopathy related to migraine; migraine vertigo). [11]

DIAGNOSTIC CRITERIA

A. At least five episodes meeting criteria with vestibular symptoms of moderate or severe intensity, lasting between five minutes and 72 hours and at least half of the episodes are associated with at least one of the following three migraine characteristics: 1. headache with at least two of the following characteristics: a) unilateral location, b) pulsating quality, c) moderate or severe intensity, d) aggravation from routine physical activity. Besides, photophobia and phonophobia. A visual aura can be present or not. But something indispensable is that it cannot be better explained by another ICHD-3 diagnosis or by another vestibular disorder. This diagnosis must especially be considered when a current or history of migraine without aura or Migraine with aura is present. [12]

Therefore, at least five episodes of vestibular symptoms of moderate to severe intensity, lasting between 5 minutes to 72 hours, with a current or previous history of migraine with or without aura according to the ICDH. One or more migraine features in at least 50% of vestibular episodes:

Headache with at least two of the following characteristics: unilateral, throbbing, pain of moderate or severe intensity, with aggravation to routine physical activity, photophobia and phonophobia and the presence of visual aura, can be present. [11]

It is important to note that the symptoms should not be attributed to another vestibular disease or to a diagnosis that falls under another section of the ICDH. [9]

There are a synonymies for this entity, among these are; a) Migraine vertigo, b) Vertiginous migraine c) Migraine associated with vertigo, d) Migraine associated with dizziness, e) Migraine associated with vestibulopathy, f) Benign recurrent vertigo [11]

The presentation before the provocation of an episode can be an essential clue for VM diagnosis; positional changes, visual stimuli, rapid movements of the head, menstruation, stress, lack of sleep, dehydration, and certain foods can trigger migraine attacks. The sensitivity and specificity of each of these precipitating factors have not been adequately studied. [13]

CLINICAL PICTURE

A good portion of patients has a family history of migraine. The main clinical manifestations are the presence of a throbbing headache, associated with photophobia, sonophobia (90%), nausea (80%), and very frequently anxiety (70%); more than half of those who suffer it present vertigo and a third part present a feeling of dizziness. Motion sickness is present in two out of every three migraineurs; the picture is like migraine, more frequent in women and even more during menstruation. [14]

Aura can present as tinnitus, associated or not with muffling of sound, auditory pain, visual or sensitive aura. It can also present as a brain stem aura (1.1.2) ICHD-3, being considered typical if at least two manifestations of the brainstem present and revert (dysarthria, vertigo, tinnitus (tinnitus), hearing loss, diplopia, non-attributable ataxia a sensory deficit, alteration (decrease) in the level of consciousness (GCS score less than 13 points), without the presence of motor or retinal symptoms. It is important to always consider that the migraine aura lasts from 5 to 60 minutes and is usually accompanied by a headache. [15]

The vestibular manifestations are vertigo, dizziness, rocking, inclination, falling sensation, floating sensation, wiggling, sliding, multidirectional movement, positional vertigo. [11]

The characteristics of headache in MV are that it occurs between 1 to 3 out of 4 of the cases (therefore, its absence does not rule out vestibular migraine). It is usually less severe than in common migraine, and vertigo is frequently more prominent, visual aura occurs in one-third of patients. Photophobia and sonophobia are found in 70 to 90% of cases. [8]

Figure 1.

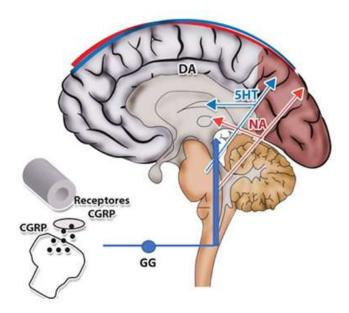

Migraine etiology is unknown, and its pathophysiology remains unclear; however, the trigeminal-vascular complex (TCC) seems to be the cornerstone of physiological alterations in vestibular migraine. Migraine must be approached as a complex disorder of brain networks on to genetic basis; its symptoms involve the multiple cortical, subcortical, and especially brainstem regions. [16]

Migraine is a neuronal networks disorder in subcortical and cortical brain circuits involved in headache and a deficient sensory processing; it is controversial if these changes are genetically determined or due to chronic pain and vestibular manifestations; in fact, all are possible. Three genetic

markers are consistent in association with MV: rs2651899 in the PRDM16 gene, rs10166942 in theTRPM8 gene, and rs11172113 in the LRP1 gene. Several structures in the peripheral and central nervous system are involved; meninges, trigeminal nerve, vascular anterior and posterior (vertebrobasilar) system, trigemino-cervical complex, multiple nucleus of the brainstem, hypothalamus, thalamus and cerebral cortex. [17]

According to the current scientific migraine perspective, this analysis was divided into **a**) **inter-ictal stage** (brain alterations in migraine people, without migraine and vestibular attack); **b**) **ictal stage**. [18]

Symptom (s)	Anatomical area	Neurotransmitter/neuro modulator
Dysarthria, vertigo, tinnitus hearing loss, diplopia, non- attributable ataxia a sensory deficit, alteration (decrease) in the level of consciousness	Vestibular and cochlear nucleus, olivary and reticular activating system (RAS)	Acetyl-choline and norepinephrine
Yawning	Hypothalamus	Antidiuretic hormone
Nausea/vomiting	Hypothalamus /brainstem (solitary nucleus, periaqueductal grey)/insula	Dopamine
Mood alterations (depression, irritability)	The connection between the hypothalamus and other structures of the limbic system/insula	Dopamine
Fatigue	The connection between the hypothalamus and other structures of the limbic system	Dopamine
Difficulty concentrating	Hypothalamus /frontal cortex	Dopamine
Alterations to the sleep cycle, dietary changes; symptoms of dysautonomia	Hypothalamus/insula	Hypocretin/orexin/melato nin
Cravings	Ventral tegmental area/nucleus accumbens/amygdala	Cholecystokinin
Photo/phono/osmophobia	Locus coeruleus (NA)/occipital cortex/temporal cortex/insula	Noradrenaline
Neck stiffness	Hypothalamus/trigeminocervicalcomplex	CGRP

Table 1: Premonitory symptoms, neuroanatomical areas, and neurotransmitter/neuromodulator involvement. (It was adapted and modified from Gago-Veiga AB)(19)

DIFFERENTIAL DIAGNOSIS

The differential diagnoses that we must include are 1. Meniere's disease, 2. Somatoform vertigo (primary or secondary that develops after vestibular vertigo) 3. Benign paroxysmal positional vertigo (BPPV) 4. Transient cerebral ischemia of the posterior circulation (TIA), 5.Syncope and orthostatic hypotension, 6. Vestibular paroxysm, and 7. Type 2 episodic ataxia.(20)

Benign paroxysmal positional vertigo and vestibular migraine can present only with positional vertigo, thus mimicking benign paroxysmal positional vertigo (BPPV).

Differentiation may require direct clinical observation of nystagmus during the acute phase. In vestibular migraine, the positional nystagmus is usually persistent and does not align with an isolated semicircular canal. Symptomatic episodes tend to be shorter in vestibular migraine (minutes to days rather than weeks) and more frequent (several times a year in vestibular migraine instead of once every several years in BPPV). [21]

Vertebrobasilar transient ischemic attacks (TIA) should be considered in the differential diagnosis, especially in older patients, if there are vascular risk factors, sudden onset of symptoms, less than one year of full attack history, and evidence of vascular disease in the vertebral or basilar arteries demonstrated by CT angiography, MRI angiography or Doppler ultrasound. [22]

Vestibular Paroxysmia is a controversial disorder caused by vascular compression of the vestibular nerve. It presents as brief vertigo attacks, lasting between one and several seconds, recurring several times a day, and associated with hemifacial spasm. Successful prevention of seizures using carbamazepine or oxcarbazepine supports the diagnosis. [23]

Psychiatric dizziness is associated with anxiety and depression and can cause dizziness and complicate a vestibular disorder's diagnosis. Anxiety-related dizziness is characterized by its occurrence in specific situations, hyperventilation, autonomic activation, catastrophic thinking, and avoidance behavior. [9]

Meniere's Disease usually presents with vertigo episodes, associated with tinnitus and hearing loss. As this picture repeats itself the hearing loss increases, initially unilaterally but with time, both ears are affected. Differential diagnosis is complicated because half of the patients with Meniere have a migraine, and besides, half of the patients with a Meniere attack will then have a migraine. Meniere's disease is distinguished from vestibular migraine because sensorineural deafness is seldom unilateral. Discrete bilateral deafness can be found more in MV. It also affects more women with less difference than MV vertigo, usually between 20 minutes and 12 hours. However, the differential diagnosis can be difficult. [24]

INTERICTAL MANIFESTATIONS (VESTIBULAR)

Dizziness can often be induced visually in 9 out of 10 patients; it can also present with head movement in 6 out of 10 patients, benign positional vertigo reproduces in 1 out of 10 patients, and paroxysmal vestibular symptoms occur in 10% of patients. In contrast, dizziness can become persistent in half of all patients. [25]

TREATMENT

The dietary hygiene measures mainly include avoiding wakefulness, foods with aspartame, monosodium glutamate, and tyramine, perfume

odors, head trauma, and sudden changes in position— climbing heights or rides. [26] Once the acute attack has occurred, we can administer the traditional treatment, which we could divide into a) Non-specific (NSAIDs) and b) specific (triptans) and add the new therapeutic options that we now have: 1. Gepantes (ubrogepant, rimegepant) and 2. Lasmidatan. When the symptoms occur with a frequency greater than three per month, it may be necessary to propose to the patient to use preventive management: a) Traditional: antidepressants (tricyclics, IRSS), beta-blockers (propranolol), Ca channel blockers (verapamil, flunarizine) and the new drugs, molecularly explicitly designed for the treatment of migraine: monoclonal antibodies directed at the CGRP receptor or ligand. [27]

Of course, the management of comorbidities is mandatory. Sometimes we can choose a prophylactic that helps us control both problems, for example, for depression, an IRSS, for anxiety if a tricyclic such as amitriptyline is not very important, for overweight, we can use an antiepileptic such as topiramate; for hypertension, a beta-blocker such as propranolol or a Calcium channel blocker such as verapamil. It may be necessary to associate an antiemetic (metoclopramide) in these patients, if anxiety is significant a benzodiazepine, and sometimes if the manifestations are very severe antidopaminergic (chlorpromazine). [26]

DRUG	DAYLY DOSE	ADVERSE EFFECTS
BETA-BLOCKERS		
PROPRANOLOL	80-240 mg	Hypotension, fatigue, asthenia
TIMOLOL	10-50 mg (two dose)	
ANTIEPILEPTIC DRUGS		
VALPROATE	250 a 1000 mg (two dose)	Alopecia, weight gain, tremor, teratogenicity
TOPIRAMATE	50 a 100 mg (two dose)	Paresthesias, bradypsychia, nephrolithiasis, angle-closure glaucoma
GABAPENTINE	300 a 3600 mg (three dose)	Edema, sedation, fatigue
ANTIDEPRESSANTS		
NORTRIPTYLINE	10 a 150 mg/day	Weight gain, dry mouth, dizziness
AMITRIPTYLINE	12.5 a 150 mg/day	Weight gain, dry mouth, constipation, drowsiness
VENLAFAXINE	75-150 mg	Nausea, vomiting
CALCIUM CHANNEL BLOCKER		
VERAPAMIL	80-240 mg/daily (two dose)	Constipation, AV conduction disturbances
ANGIOTENSIN CONVERTER ENZYME		
LISINOPRIL	5-40 mg daily	Hypotension
ANGIOTENSIN RECEPTOR BLOCKER		
CANDESARTAN	8-21 mg daily	Hypotension
DOPAMINE ANTAGONIST		
METOCLOPRAMIDE	10-30 mg daily	Confusion,trouble sleeping, Dizziness,restlessness, sleepiness, exhaustion.
CISAPRIDE	5-40 mg	abdominal pain,
		• nausea,
		• diarrhea,

		increased frequency of urination
DOMPERIDONE	10-60 mg/total dose by day	dry mouth, abdominal cramps , diarrhea, nausea

Table 2: Prophylactic treatment of VM. Adapted from Bisdorff AR (12) and Dahlöf et al. 1(28)-

CHRONIC VESTIBULAR MIGRAINE

Vestibular migraine is broadly conceptualized as episodic. However, a chronic variant has been described; although this situation seems to be more theoretical, many neurologists have faced it. The distinction between chronic vestibular migraine and comorbidity syndromes such as psychiatric dizziness can be challenging. In the future, chronic vestibular migraine may become a formally recognized category within the ICHD. [29]

CONCLUSIONS

Vestibular migraine is a common problem. Although there are well-defined diagnostic criteria, concluding the problem is not easy. The manifestations of vestibular dysfunction are characteristic and multiple. Treatment does not differ from the management of migraines. This diagnosis is undoubtedly an opportunity for medicine to define a better diagnostic and therapeutic approach to this fascinating and challenging problem.

REFERENCES

- Lempert T, Neuhauser H. Epidemiology of vertigo, migraine and vestibular migraine. J Neurol. 2009;256(3):333–338.
- Calhoun AH, Ford S, Pruitt AP, Fisher KG. The point prevalence of dizziness or vertigo in migraine—and factors that influence presentation. Headache J Head Face Pain. 2011;51(9):1388–1392.
- Hilton DB, Luryi AL, Bojrab DI, Babu SC, Hong RS, Bojrab II
 DI, et al. Comparison of associated comorbid conditions in
 patients with benign paroxysmal positional vertigo with or
 without migraine history: A large single institution study. Am J
 Otolaryngol. 2020;41(6):102650.
- 4. Colombo B, Teggi R. Vestibular migraine: who is the patient? Neurol Sci. 2017;38(1):107–110.
- Lempert T. Vestibular migraine. In Thieme Medical Publishers; 2013. p. 212–218.
- 6. Huang J, Zheng M, Tang X, Chen Y, Tong A, Zhou L. Potential of SARS-CoV-2 to cause CNS infection: biologic fundamental and clinical experience. Front Neurol. 2020;11:659.
- Neuhauser H, Lempert T. Vestibular migraine. Neurol Clin. 2009;27(2):379–391.
- Beh SC, Masrour S, Smith SV, Friedman DI. The spectrum of vestibular migraine: clinical features, triggers, and examination findings. Headache J Head Face Pain. 2019;59(5):727–740.
- 9. Stolte B, Holle D, Naegel S, Diener H-C, Obermann M. Vestibular migraine. Cephalalgia. 2015;35(3):262–270.

- Teggi R, Colombo B, Albera R, Asprella Libonati G, Balzanelli C, Batuecas Caletrio A, et al. Clinical features, familial history, and migraine precursors in patients with definite vestibular migraine: The VM-Phenotypes Projects. Headache J Head Face Pain. 2018;58(4):534–544.
- 11. Radtke A, Neuhauser H, von Brevern M, Hottenrott T, Lempert T. Vestibular migraine–validity of clinical diagnostic criteria. Cephalalgia. 2011;31(8):906–913.
- 12. Arnold M. Headache classification committee of the international headache society (ihs) the international classification of headache disorders. Cephalalgia. 2018;38(1):1–211.
- Dieterich M, Brandt T. Episodic vertigo related to migraine (90 cases): vestibular migraine? J Neurol. 1999;246(10):883–892.
- 14. Tabet P, Saliba I. Meniere's disease and vestibular migraine: updates and review of the literature. J Clin Med Res. 2017;9(9):733.
- Luzeiro I, Luís L, Gonçalves F, Pavão Martins I. Vestibular migraine: clinical challenges and opportunities for multidisciplinarity. Behav Neurol. 2016;2016.
- 16. Furman JM, Marcus DA, Balaban CD. Vestibular migraine: clinical aspects and pathophysiology. Lancet Neurol. 2013;12(7):706–715.
- Espinosa-Sanchez JM, Lopez-Escamez JA. New insights into pathophysiology of vestibular migraine. Front Neurol. 2015;6:12.
- 18. Arshad Q, Roberts RE, Ahmad H, Lobo R, Patel M, Ham T, et al. Patients with chronic dizziness following traumatic head injury typically have multiple diagnoses involving combined peripheral and central vestibular dysfunction. Clin Neurol Neurosurg. 2017;155:17–29.
- 19. Gago-Veiga AB, Vivancos J, Sobrado M. The premonitory phase: a crucial stage in migraine. Neurol Engl Ed. 2019;
- 20. Strupp M, Versino M, Brandt T. Vestibular migraine. In: Handbook of clinical neurology. Elsevier; 2010. p. 755–771.
- 21. Polensek SH, Tusa RJ. Nystagmus during attacks of vestibular migraine: an aid in diagnosis. Audiol Neurotol. 2010;15(4):241–246.
- 22. Seemungal B, Kaski D, Lopez-Escamez JA. Early diagnosis and management of acute vertigo from vestibular migraine and Ménière's disease. Neurol Clin. 2015;33(3):619–628.
- 23. Swain SK, Shajahan N, Acharya S. A scoping review of vestibular paroxysmia: An acute disabling clinical entity. J Acute Dis. 2020;9(6):248.

- 24. Radtke A, Lempert T, Gresty MA, Brookes GB, Bronstein AM, Neuhauser H. Migraine and Meniere's disease: is there a link? Neurology. 2002;59(11):1700–1704.
- 25. Shin JH, Kim YK, Kim H-J, Kim J-S. Altered brain metabolism in vestibular migraine: comparison of interictal and ictal findings. Cephalalgia. 2014;34(1):58–67.
- Bisdorff AR. Management of vestibular migraine. Ther Adv Neurol Disord. 2011;4(3):183–191.
- Lauritsen CG, Marmura MJ. Current treatment options: vestibular migraine. Curr Treat Options Neurol. 2017;19(11):38.
- 28. Dahlöf CGH, Hargreaves RJ. Pathophysiology and pharmacology of migraine. Is there a place for antiemetics in future treatment strategies? Cephalalgia. 1998;18(9):593–604.
- 29. Lempert T, Olesen J, Furman J, Waterston J, Seemungal B, Carey J, et al. Vestibular migraine: diagnostic criteria. J Vestib Res. 2012;22(4):167–172.



This work is licensed under Creative Commons Attribution 4.0 License

To Submit Your Article Click Here: Submit Manuscript

DOI: 10.31579/2578-8868/152

Ready to submit your research? Choose Auctores and benefit from:

- * fast, convenient online submission
- * rigorous peer review by experienced research in your field
- * rapid publication on acceptance
- authors retain copyrights
- unique DOI for all articles
- immediate, unrestricted online access

At Auctores, research is always in progress.

Learn more www.auctoresonline.org/journals/neuroscience-and-neurological-surgery