

Journal of Clinical Surgery and Research

Wei Liu *

Open Access

Case Report

Immune-checkpoint inhibitor-induced colitis in a patient with lung cancer

Zhi Yang 1,2 , Li-Hua Tang 3,4 , Wei Liu 1,2*

¹Institute of Digestive Disease, China Three Gorges University, Yichang, China.

*Corresponding author: Wei Liu, Ph.D., Institute of Digestive Disease, China Three Gorges University, 8 Daxue Road, Yichang 443000,

Received date: May 10, 2021: Accepted date: May 14, 2021: Published date: May 17, 2021.

Citation: Z Yang, Li-H Tang, W Liu. (2021) Immune-checkpoint inhibitor-induced colitis in a patient with lung cancer. Journal of Clinical Surgery and Research. 2(2) DOI: 10.31579/2768-2757/015

Copyright: ©2021 Wei Liu, This is an open-access article distributed under the terms of the Creative Commons Attribution License, which permits unrestricted use, distribution, and reproduction in any medium, provided the original author and source are credited.

A 62-year-old man was hospitalized in the emergency room because of severe and persistent abdominal pain with bloody diarrhea (14 stools per day over baseline). He had peritoneal signs, with severe periumbilical tenderness and active bowel sounds. Computed tomography of the abdomen revealed thickened wall of the colon. Laboratory evaluation revealed a hemoglobin level of 11.5 g per deciliter (normal range, 13.5 to 17.5). For the previous 4 weeks, the patient had been taking the immunecheckpoint inhibitor toripalimab (targeting programmed death 1, 240 mg once daily) for small-cell lung cancer. Stool tests for Clostridioides difficile infection and other gastrointestinal pathogens yielded negative results. A colonoscopy revealed numerous erosions/ulcers with marked erythema, absent vascular pattern, and friability (Figure A). Biopsy specimens from the colon confirmed severe inflammatory changes, well differentiated glands, crypt abscess, diffuse inflammatory cell infiltration and plasma cell aggregation (Figure B, H&E, original magnification, ×100). Then, the patient received the diagnosis of immune-checkpoint inhibitor-induced colitis based on these findings. After discontinuation of the offending agent with the diagnosis of immune-checkpoint inhibitorinduced colitis, treatment with methylprednisolone (120 mg once daily) was initiated. The patient's symptoms gradually disappeared within 3

weeks and he was discharged from the hospital. 3 months later, a followup colonoscopy confirmed that the colonic mucosa had completely healed. Immune checkpoint inhibitors have changed the treatment landscape for oncology, replacing the prior standard of care for most malignancies, producing durable remissions but also causing extensive inflammatory toxicities, collectively referred to as immune-related adverse events[1, 2]. Colitis, typically presenting as diarrhea, is the single most common gastrointestinal toxicity from immune checkpoint inhibitors, which affects approximately 30% of patients [3, 4]. The clinical characteristics of colitis associated with immune-checkpoint inhibitor have not been documented in detail[5]. Severe colitis may result in severe dehydration and perforation indicating possible surgical intervention[6]. Histopathological features and endoscopic lesions of immune checkpoint inhibitor-induced colitis are vividly similar to an inflammatory bowel disease flare[7, 8]. Timely diagnosis and management of immunecheckpoint inhibitor-induced colitis depends on valuable endoscopic and histologic information provided by early colonoscopy[9]. Corticosteroid regimen is the first choice for patients with immune checkpoint inhibitorinduced diarrhea and colitis. Meanwhile, infliximab may be an alternative in cases of corticosteroid failure[10].

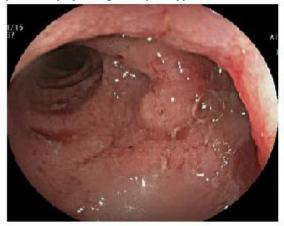

Figure A Figure B

Auctores Publishing - Volume 2(2)-015 www.auctoresonline.org ISSN: 2768-2757

²Department of Gastroenterology, Yichang Central People's Hospital, Yichang, China.

³Institute of Pathology, China Three Gorges University, Yichang, China

⁴Department of Pathology, Yichang Central People's Hospital, Yichang, China.

J Clinical Surgery and Research Copy rights @ Wei Liu et.al.

Acknowledgements

Funding: This work was supported by National Natural Science Foundation of China (31600134).

Footnote

Conflicts of Interest: The authors have no conflicts of interest to declare.

Ethical Statement: The authors are accountable for all aspects of the work in ensuring that questions related to the accuracy or integrity of any part of the work are appropriately investigated and resolved. Written informed consent was obtained from the patient for publication of this "Gastrointestinal Image".

Author's contributions

Collection of data: Zhi Yang.

Manuscript preparation and writing: Li-Hua Tang.

Final approval of the manuscript: Wei Liu.

References

Dougan M, Wang Y, Rubio-Tapia A, et al. (2021) AGA Clinical Practice Update on Diagnosis and Management of Immune Checkpoint Inhibitor Colitis and Hepatitis: Expert Review. Gastroenterology. 160(4):1384-1393.

- Bellaguarda E, Hanauer S. (2020) Checkpoint Inhibitor-Induced Colitis. Am J Gastroenterol. 115(2):202-210.
- Reddy HG, Schneider BJ, Tai AW. (2018) Immune Checkpoint Inhibitor-Associated Colitis and Hepatitis. Clin Transl Gastroenterol, 2018,9(9):180.
- Dolladille C, Ederhy S, Sassier M, et al. (2020) Immune Checkpoint Inhibitor Rechallenge After Immune-Related Adverse Events in Patients With Cancer. JAMA Oncol. 6(6):865-871.
- Prieux-Klotz C, Dior M, Damotte D et al. (2017) Immune Checkpoint Inhibitor-Induced Colitis: Diagnosis Management. Target Oncol. 12(3):301-308.
- Som A, Mandaliya R, Alsaadi D, et al. (2019) Immune checkpoint inhibitor-induced colitis: A comprehensive review. World J Clin Cases. 7(4):405-418.
- Nishida T, Iijima H, Adachi S. (2019) Immune checkpoint inhibitor-induced diarrhea/colitis: Endoscopic and pathologic findings. World J Gastrointest Pathophysiol. 10(2):17-28.
- Cheung VTF, Gupta T, Olsson-Brown A, et al. (2020) Immune checkpoint inhibitor-related colitis assessment and prognosis: can IBD scoring point the way? Br J Cancer. 123(2):207-215.
- Spain L, Diem S, Larkin J. (2016) Management of toxicities of immune checkpoint inhibitors. Cancer Treat Rev. 44:51-60.
- Tian Y, Abu-Sbeih H, Wang Y. (2018) Immune Checkpoint Inhibitors-Induced Colitis. Adv Exp Med Biol. 995:151-157.



This work is licensed under Creative Commons Attribution 4.0 License

To Submit Your Article Click Here: Submit Manuscript

DOI: 10.31579/2768-2757/015

Ready to submit your research? Choose Auctores and benefit from:

- fast, convenient online submission
- rigorous peer review by experienced research in your field
- * rapid publication on acceptance
- authors retain copyrights
- unique DOI for all articles
- immediate, unrestricted online access

At Auctores, research is always in progress.

Learn more www.auctoresonline.org/journals/journal-of-clinicalsurgery-and-research